Hospital Universitario Politécnico La Fe

Presentación de un caso clínico.

Latouche María Fernanda.
Servicio de Anatomía Patológica.

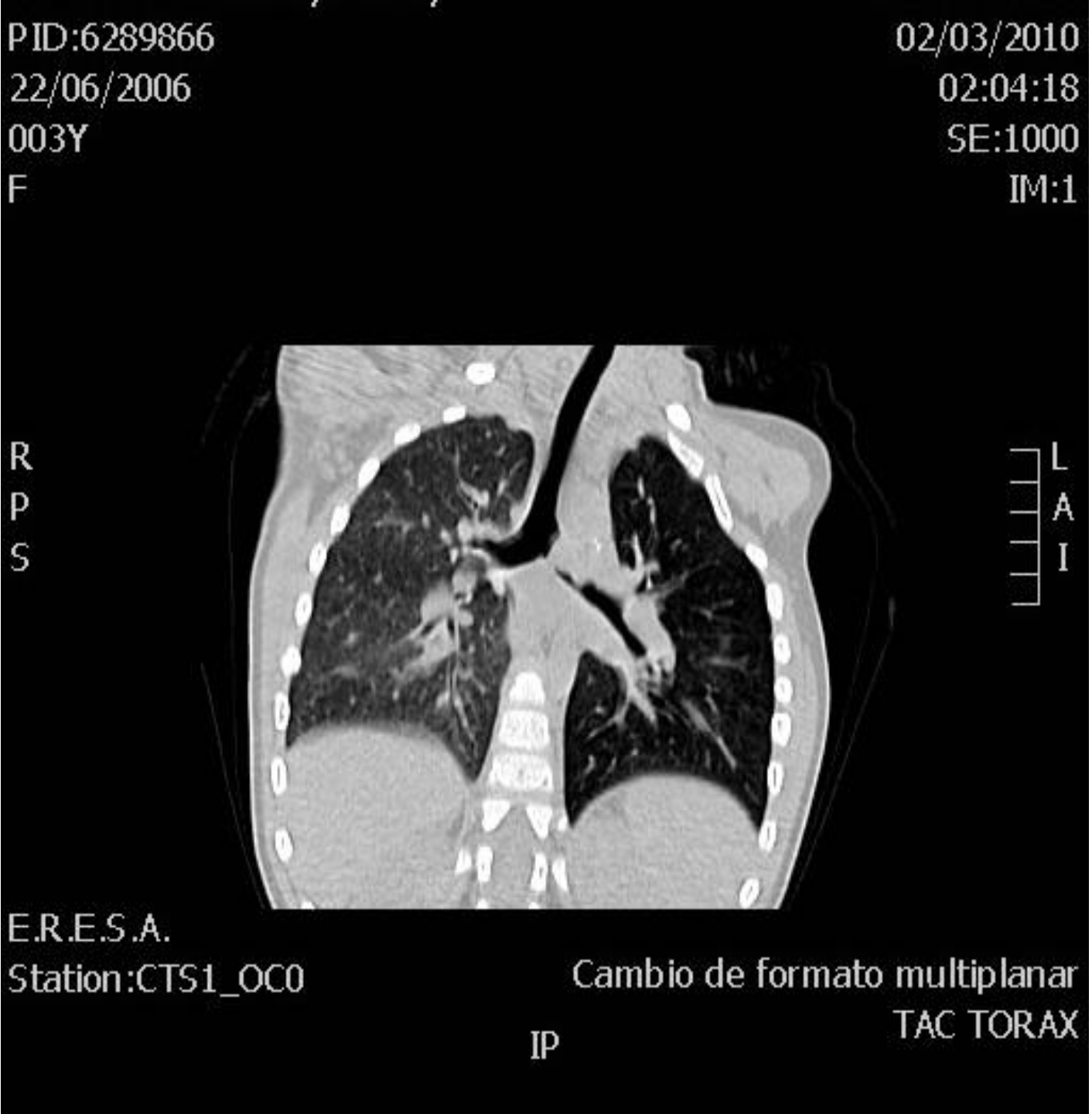

Datos Clínicos

Paciente de 3 años de edad.

FIBROBRONCOSCOPIA

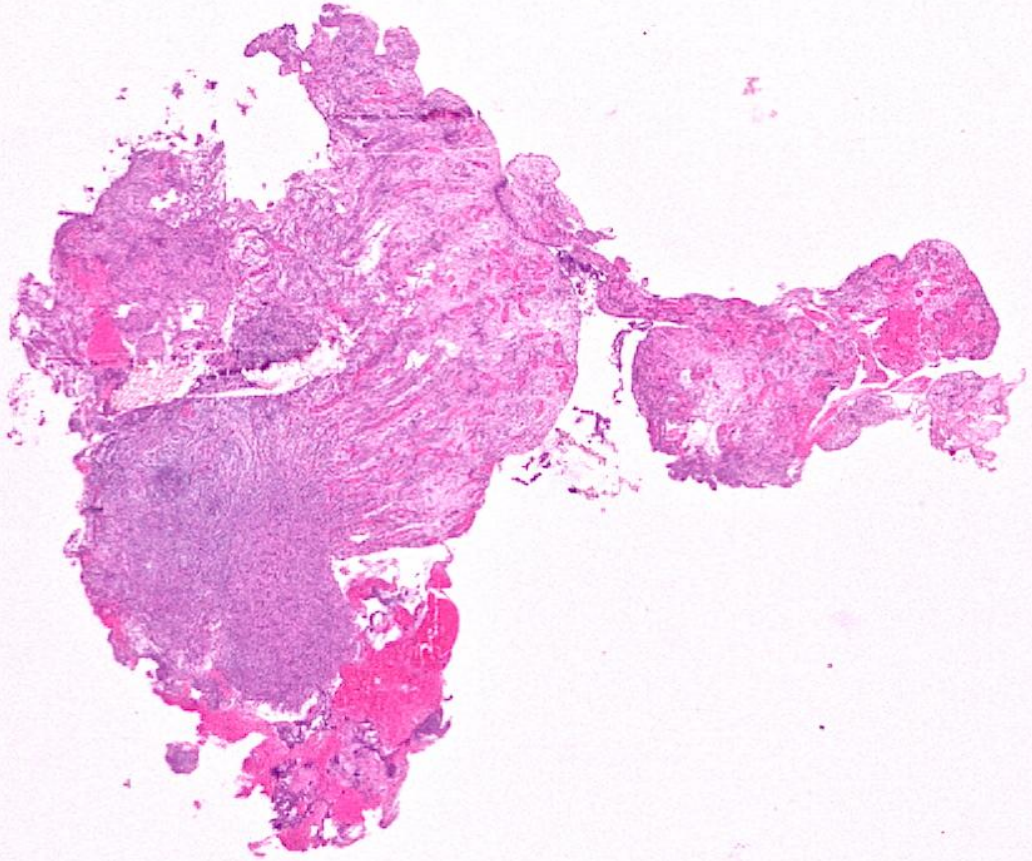

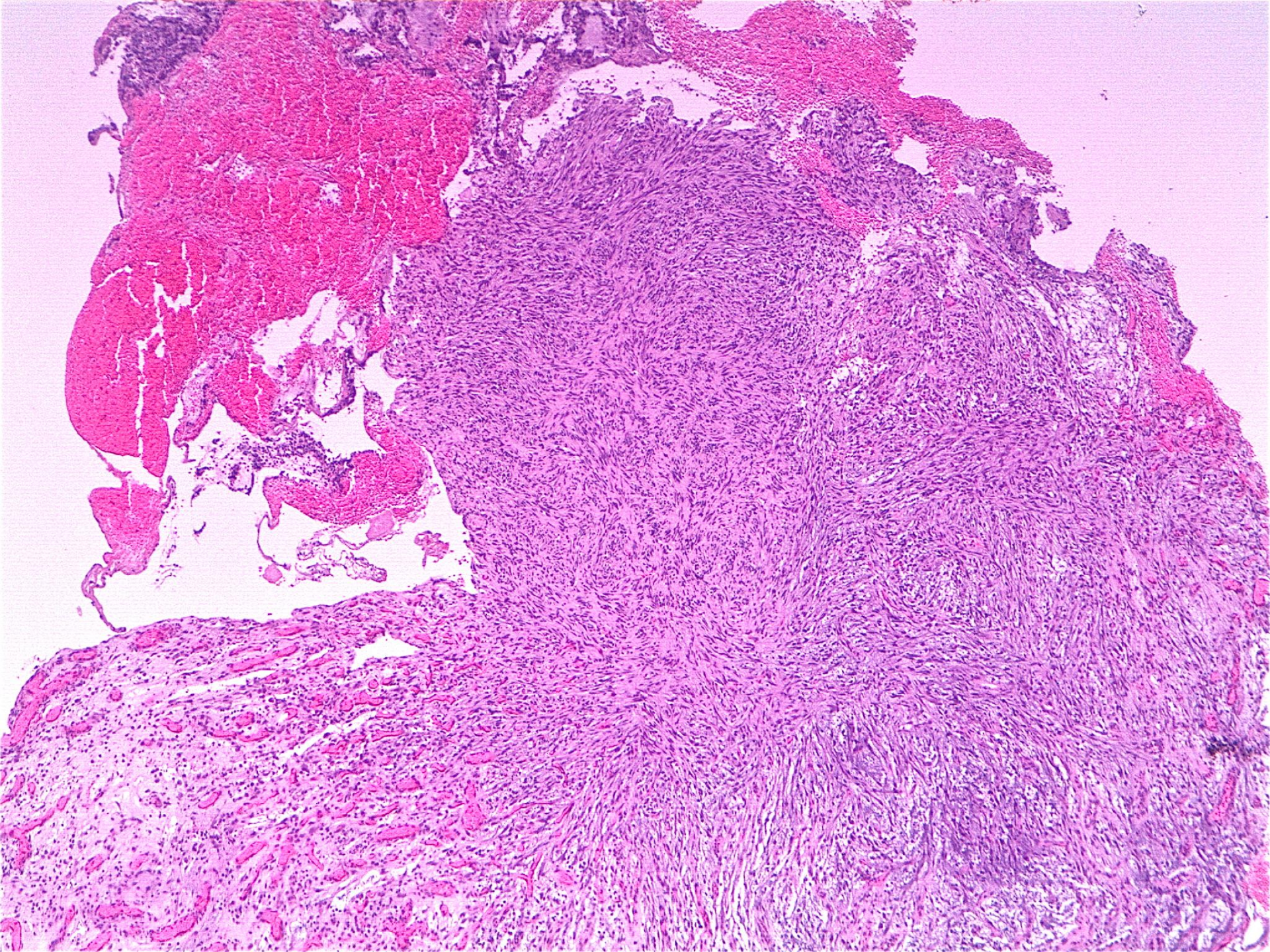

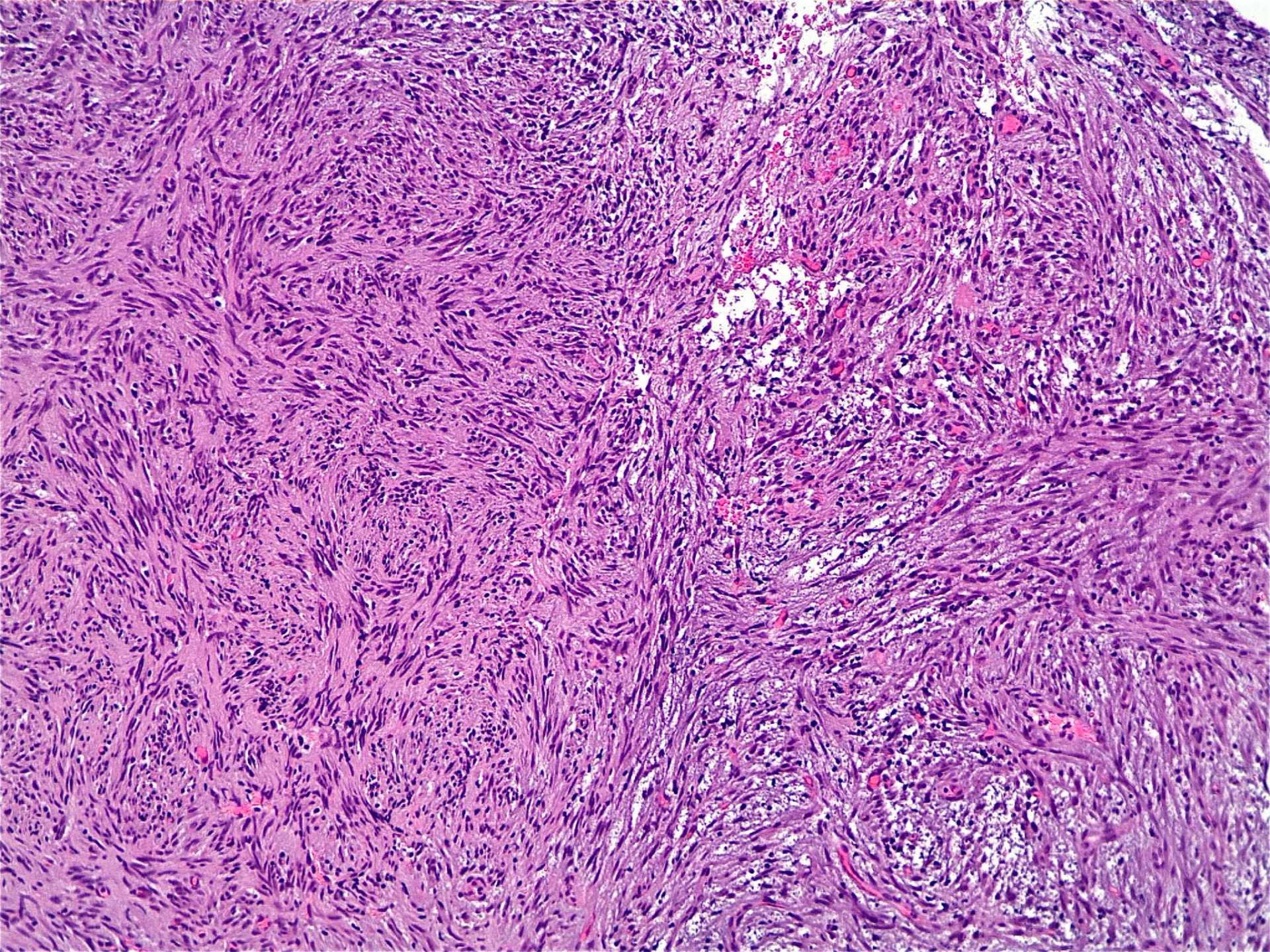

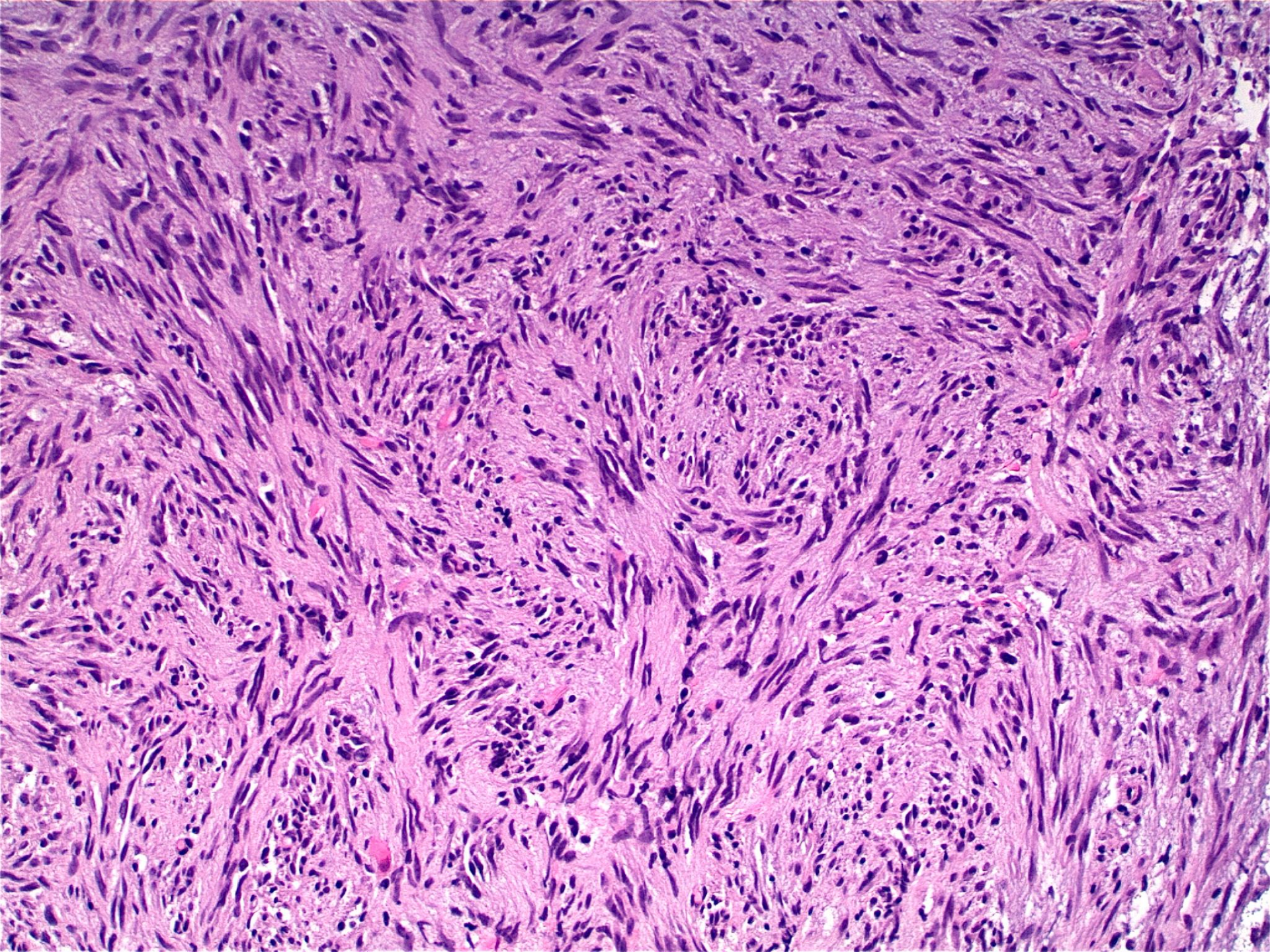

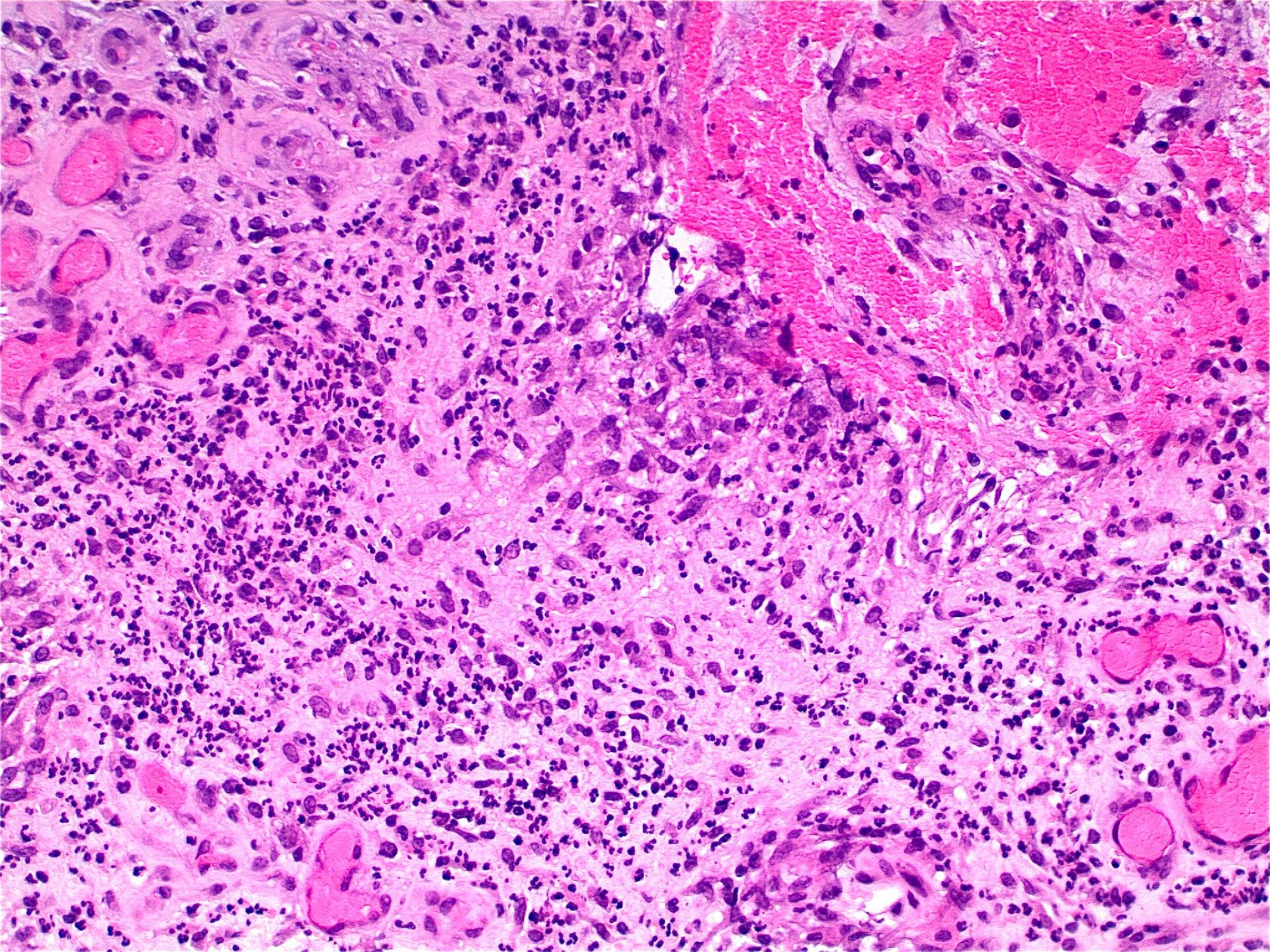

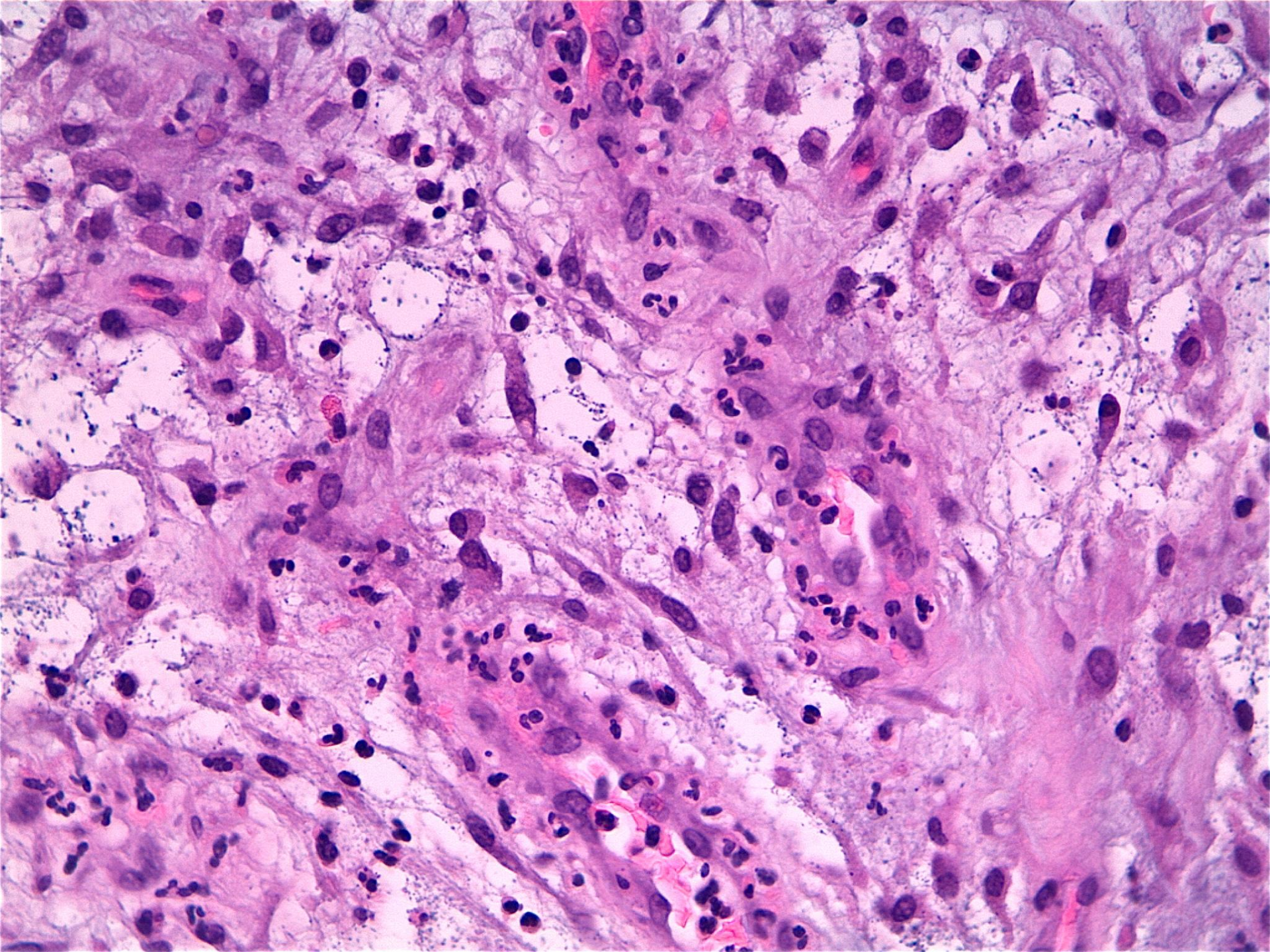

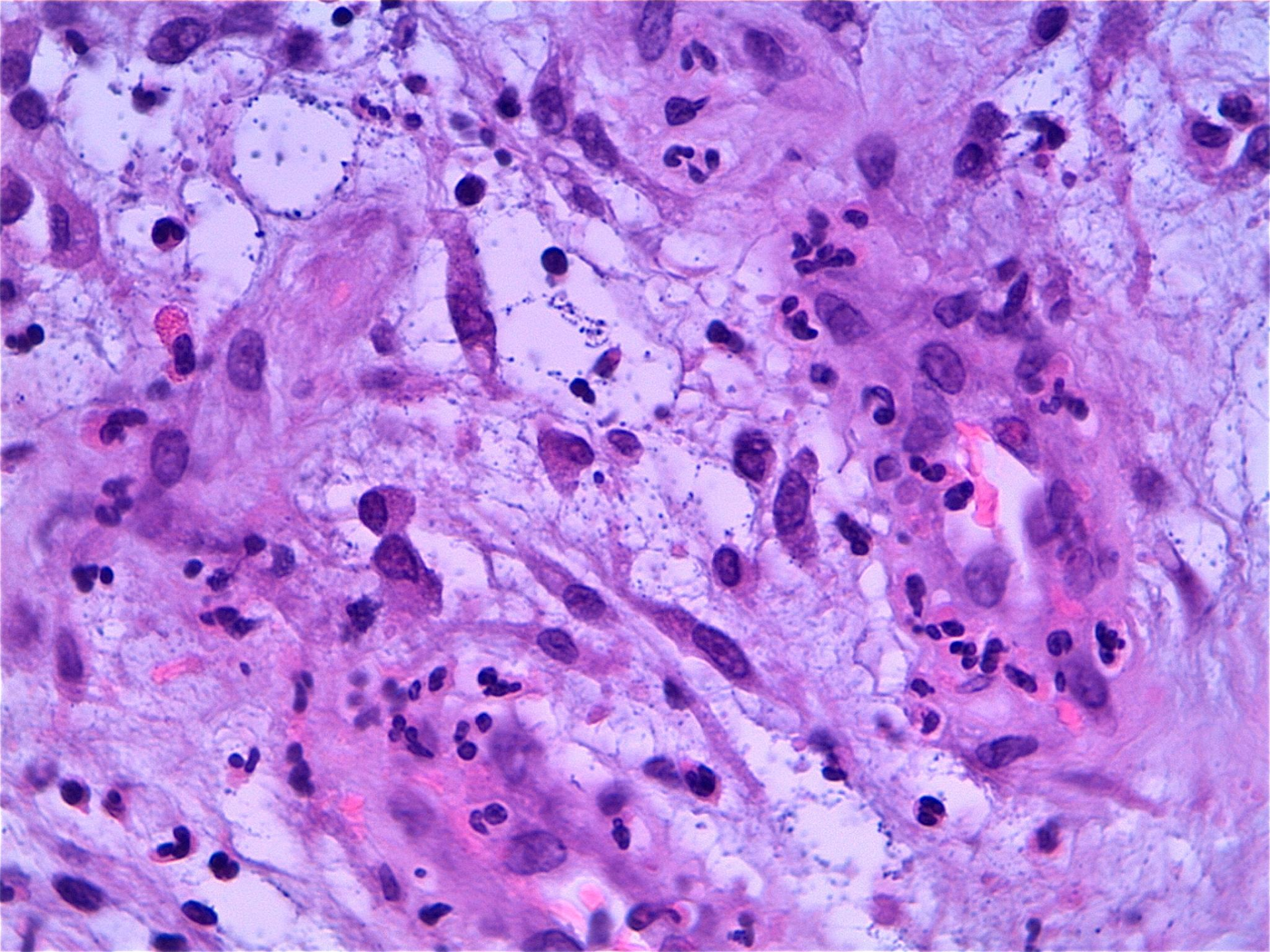

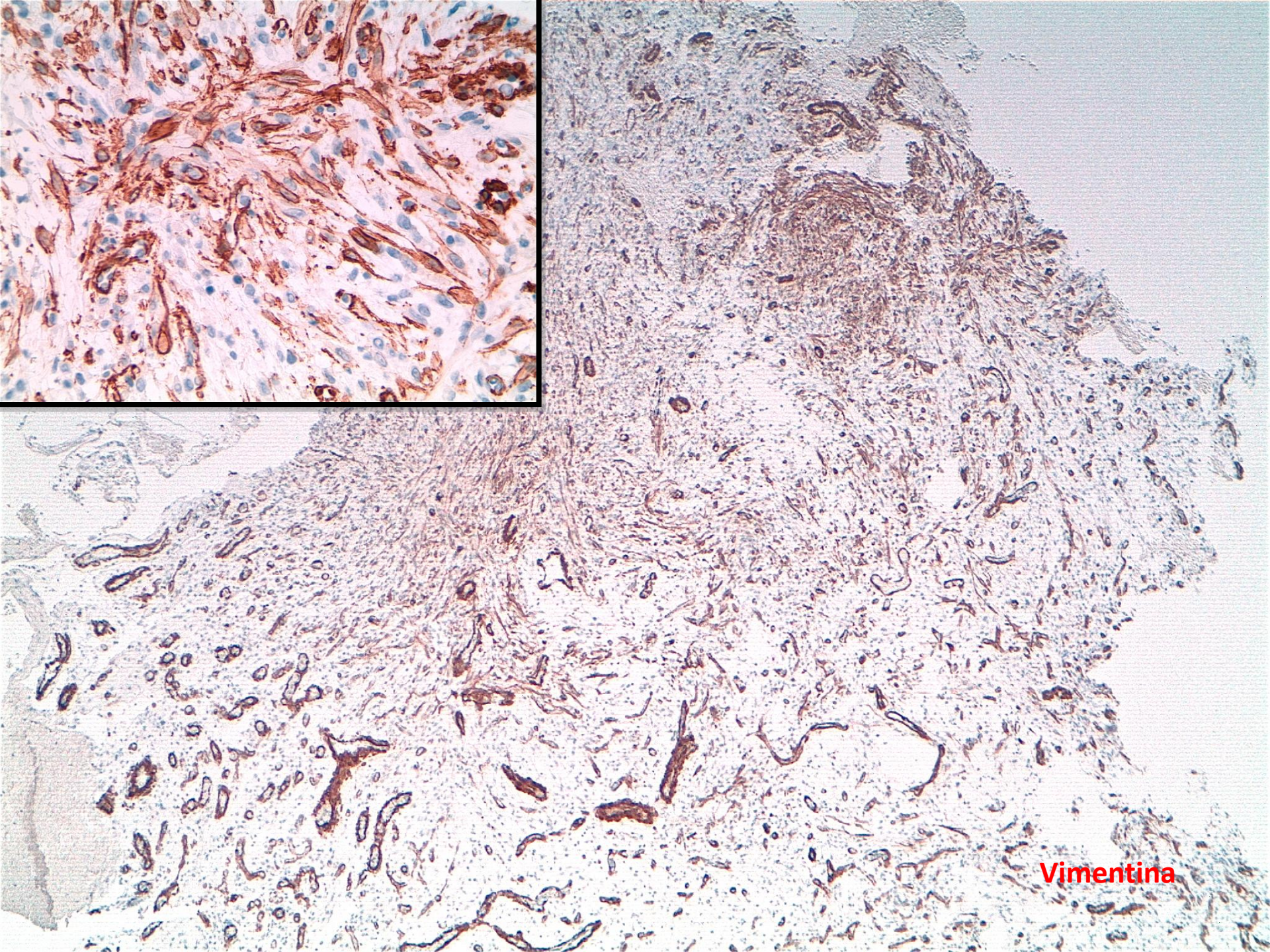
Vimentina

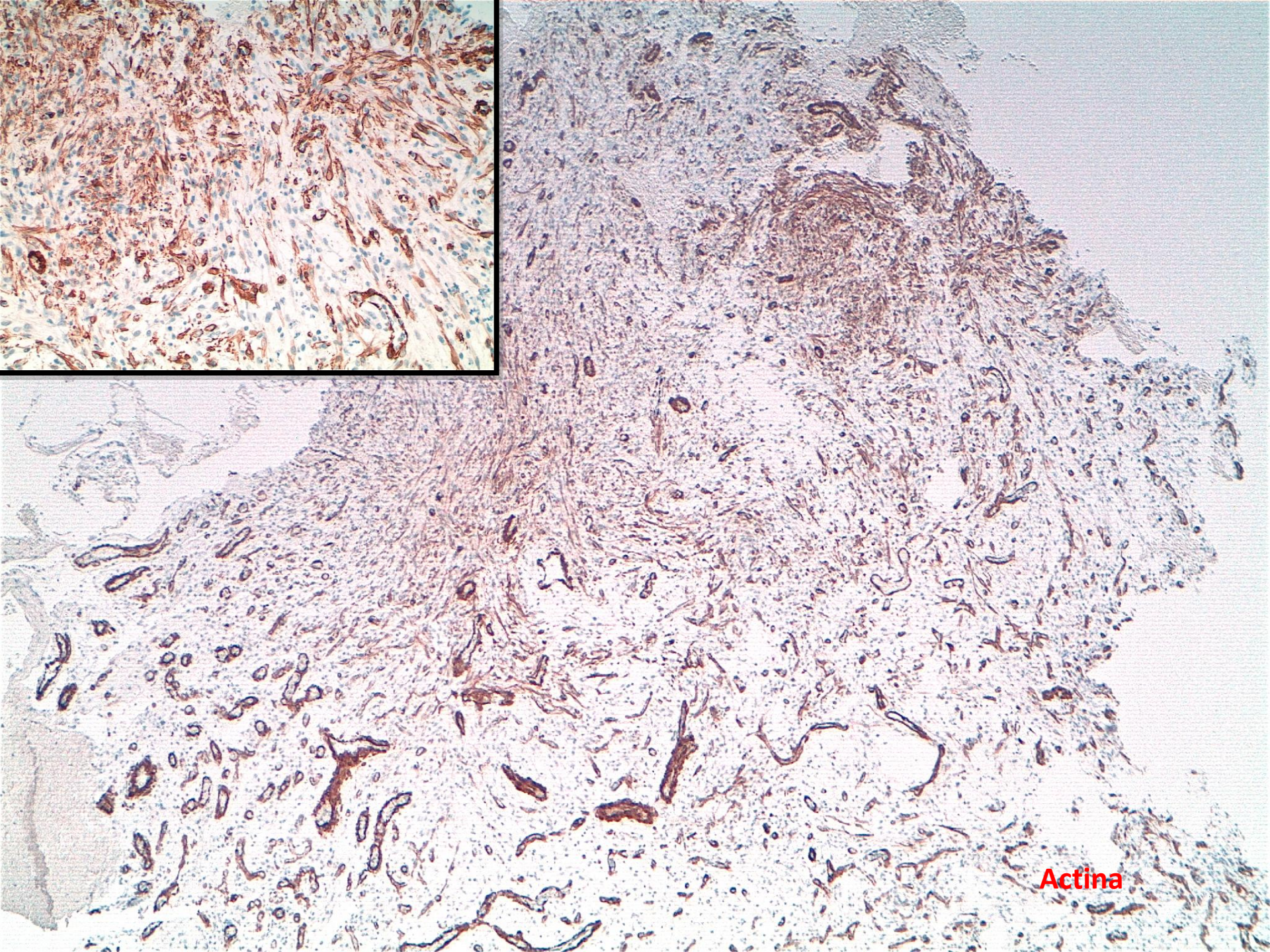
Actina

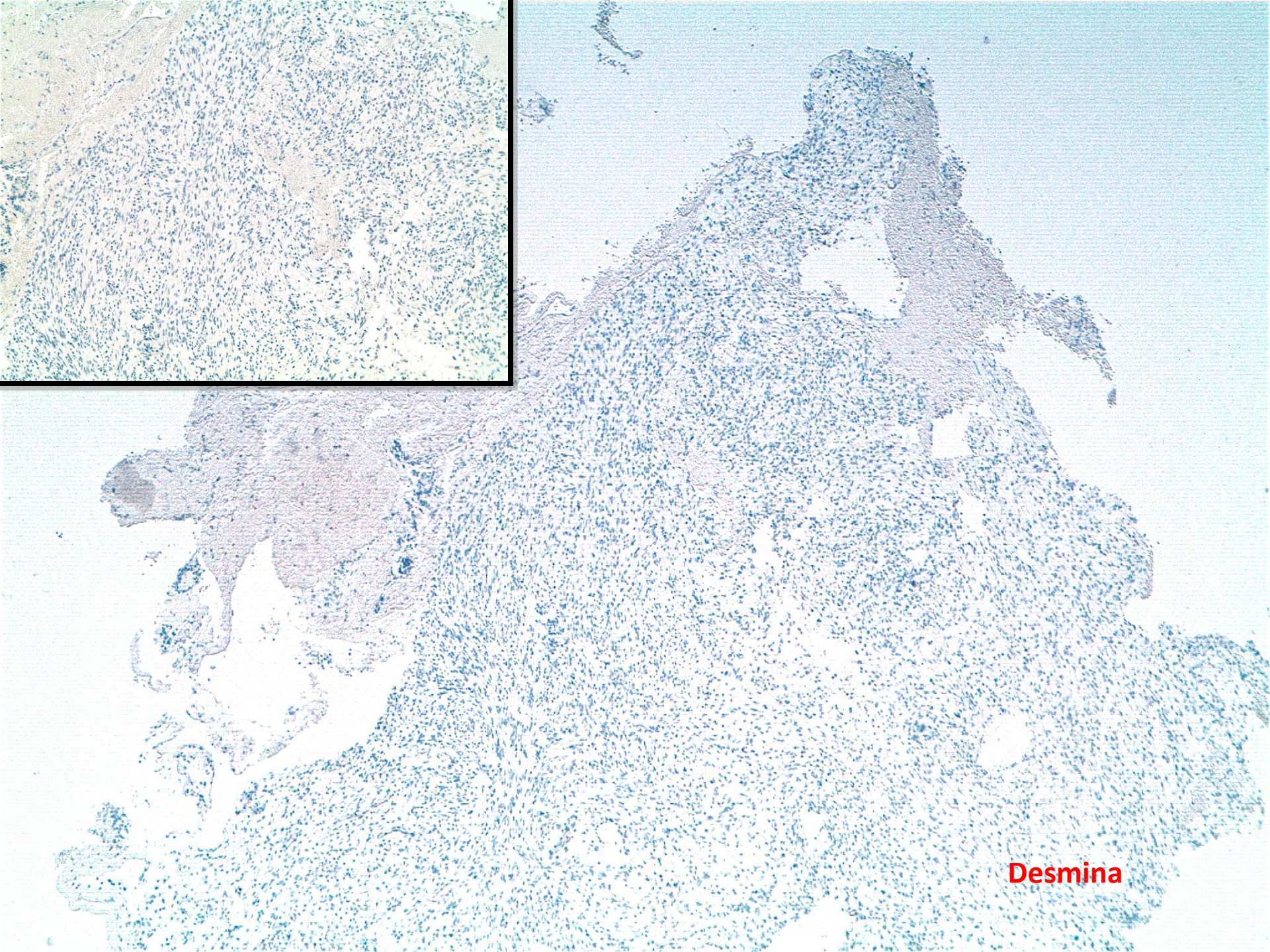
Desmina

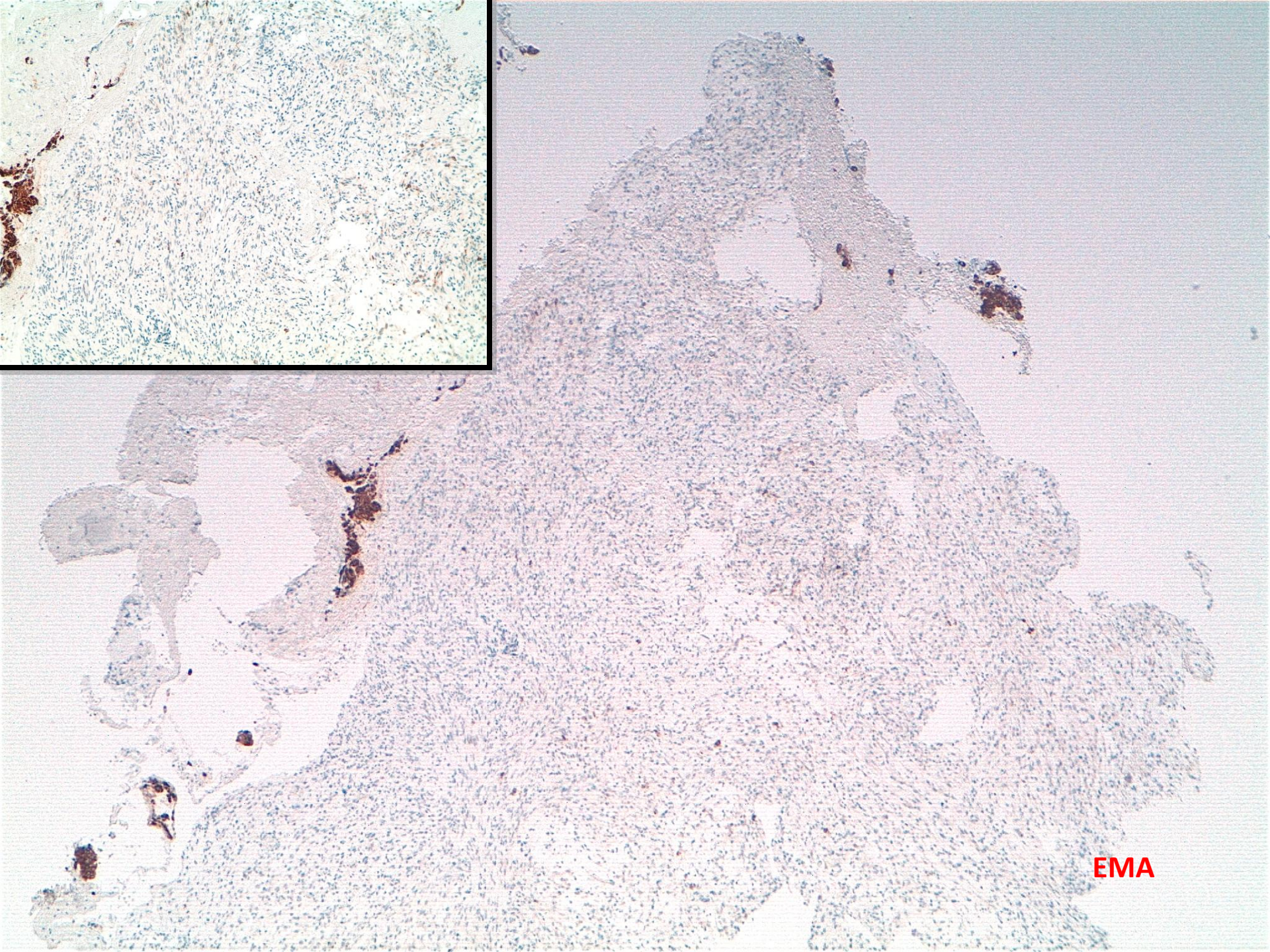
EMA

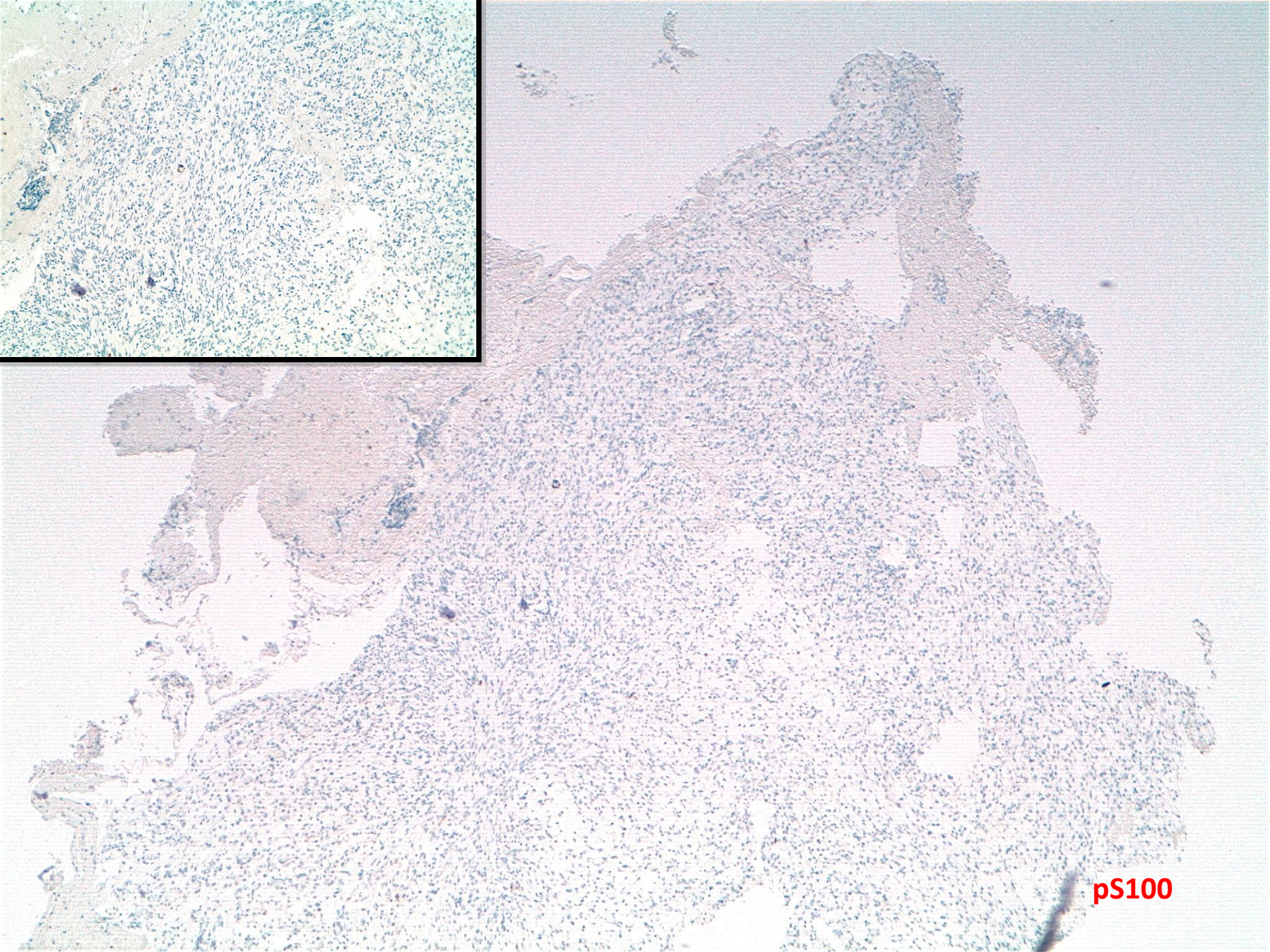
pS100

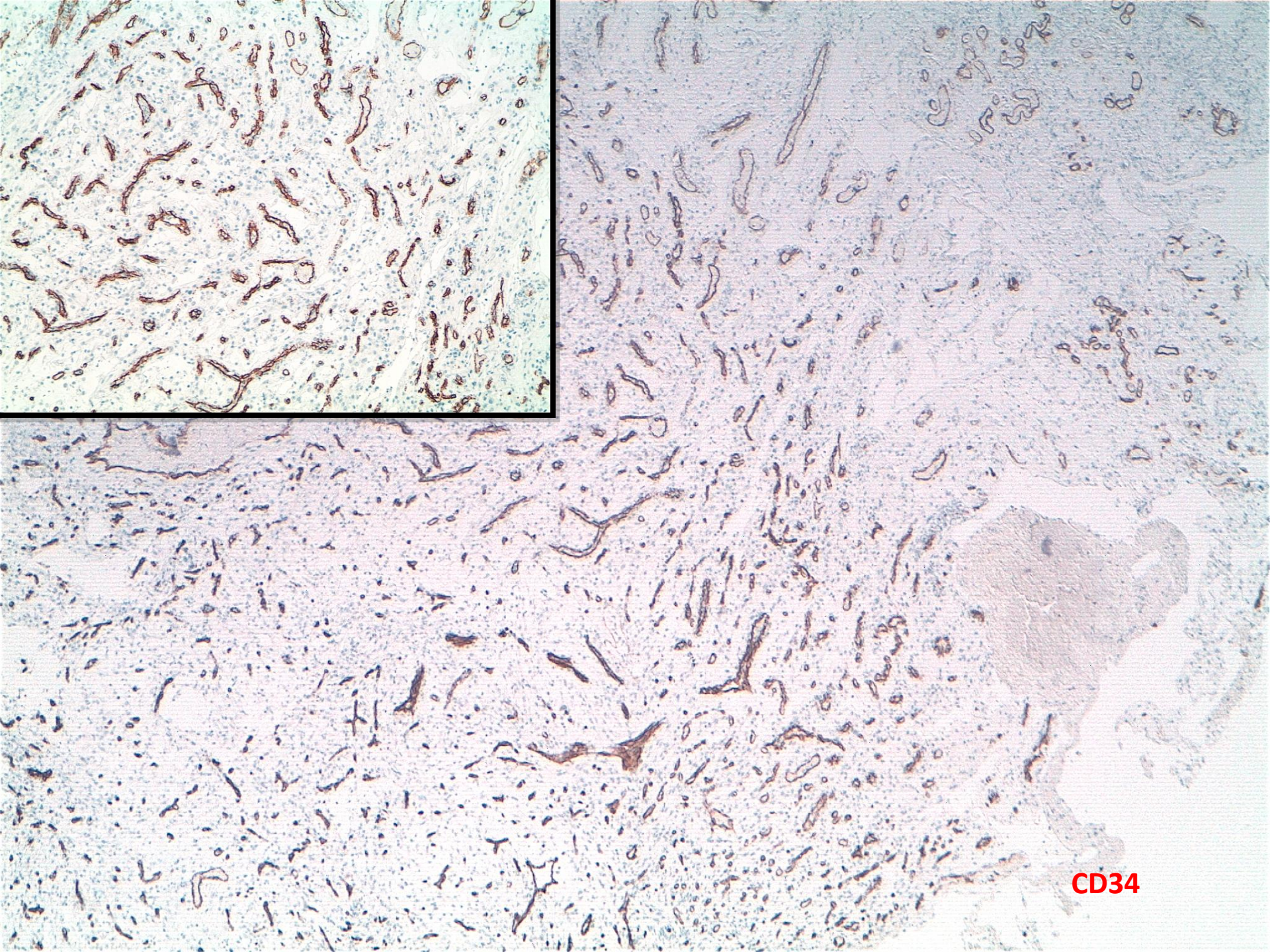
CD34

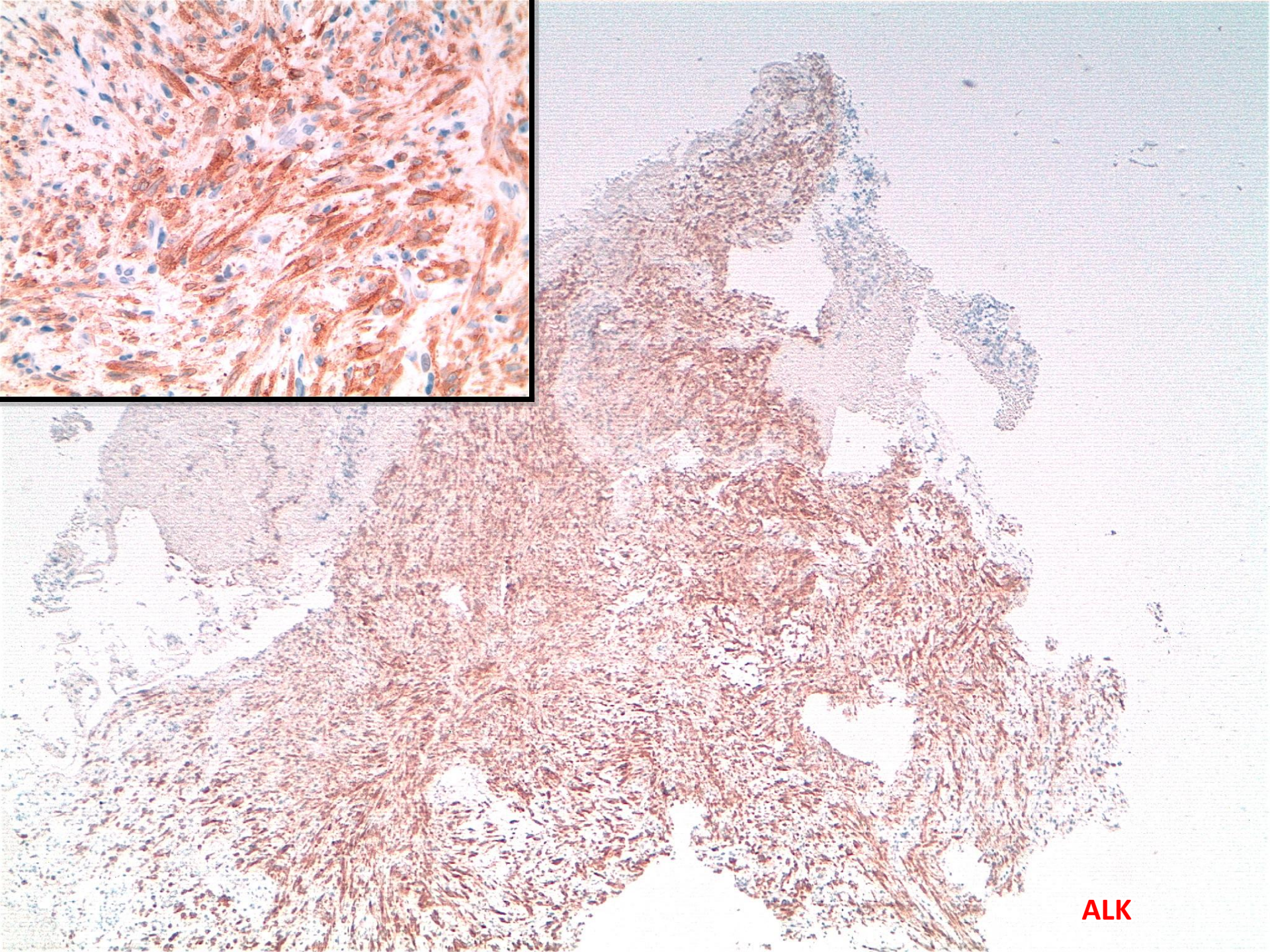
ALK

Tumor miofibroblástico inflamatorio endobronquial.